

Analysis of Filaggrin Mutations and Expression in Corneal Specimens from Patients with or without Atopic Dermatitis

Thabo Lapp^{a, d} Claudia Auw-Haedrich^a Thomas Reinhard^a Rhiannon Evans^d
Elke Rodríguez^c Stephan Weidinger^c Thilo Jakob^b

^aUniversity Eye Hospital, and ^bAllergy Research Group, Department of Dermatology, University Medical Centre Freiburg, Freiburg im Breisgau, and ^cDepartment of Dermatology, Venereology and Allergy, Christian Albrechts University Kiel, Kiel, Germany; ^dDivision of Infection and Immunity, University College London, London, UK

Key Words

Atopic dermatitis · Filaggrin · *FLG* gene · Keratitis · Cornea

Abstract

Background: Filaggrin is expressed in the epidermis and is essential for the maintenance of the epidermal barrier. Null mutations within the filaggrin gene (*FLG*) lead to a disturbed epidermal barrier and are associated with a significantly increased risk of atopic dermatitis (AD). The association of AD with ocular surface disorders prompted us to speculate that common *FLG* mutations may be particularly prevalent in AD patients with ocular comorbidities. **Methods:** Corneal buttons and biopsies from AD patients with ocular involvement ($n = 11$) and from non-atopic patients ($n = 9$) with a histological diagnosis of keratitis were included in the study. DNA samples obtained from paraffin-embedded corneal specimens were genotyped for the two most common *FLG* mutations (R501X and 2282del4). Filaggrin protein expression was analysed by immunohistochemistry. **Results:** Normal skin and corneal specimens ($n = 6$) were positive for filaggrin, which could be detected in the stratum corneum of the skin and in the basal epithelial layer of the cornea. Interestingly, all AD corneal specimens as well as the specimens from keratitis patients without AD were negative for filaggrin expression. Genotyping of the *FLG* mutations R501X and 2282del4 revealed wild-type al-

leles in all analysed samples. **Conclusions:** The lack of filaggrin expression observed in the analysed corneal specimens from AD patients is not due to the two most common *FLG* mutations (R501X, 2282del4) but is most likely secondary to inflammation, as all keratitis specimens of non-AD patients showed lack of filaggrin expression as well.

© 2013 S. Karger AG, Basel

Introduction

Filaggrin is expressed in the stratum corneum (SC) of healthy skin and is essential for the regulation of epidermal homeostasis. Derived from the large, complex, highly phosphorylated precursor profilaggrin, filaggrin monomers interact with keratin intermediate filaments to form macrofibrils. In the upper layers of the SC, filaggrin monomers are further degraded to free amino acids [1] that are important in maintaining the hydration of the SC. Up to 10% of the European population are affected by filaggrin deficiency due to inheritance of a single *FLG* null mutation and suffer from dry and scaly skin and are at risk of developing atopic dermatitis (AD) [2–6]. Large-

Correspondence to: Dr. Thilo Jakob
Allergy Research Group, Department of Dermatology
University Medical Centre Freiburg
Hauptstr. 7, DE-79104 Freiburg (Germany)
E-Mail thilo.jakob@uniklinik-freiburg.de

Co-corresponding author: Dr. Thabo Lapp
University Eye Hospital Freiburg
University Medical Centre Freiburg
Killianstr. 5, DE-79106 Freiburg (Germany)
E-Mail thabo.lapp@uniklinik-freiburg.de

Table 1. List of patients involved in this case series

Patient	Histological diagnosis	Sample	Atopic disorders	Filaggrin IHC
<i>Patients with atopic disorders</i>				
1.1	Acute and chronic keratitis	CB	AD	negative
1.2	Atopic plaque	BSY	AD (since early childhood)	negative
1.3	Corneal ulcer	CB	AD	negative
1.4	Chronic keratitis with epithelial and stromal scars	CB	AD, AA, FA (peanuts, pollen, house dust)	negative
1.5	Chronic keratitis, endothelial decompensation	CB	AD, AA	negative
1.6	Corneal ulcer	CB	AD	negative
1.7	Acute and chronic keratitis	CB	AD	negative
1.8	Acute and chronic keratitis, corneal conjunctivalization	BSY	AD, AA	negative
1.9	Atopic plaque	BSY	AD, AA	negative
1.10	Acute and chronic keratitis	CB	AD	negative
1.11	Corneal amyloidosis, st.p. atopic plaques, keratitis, and corneal ulcer	CB	AD	negative
<i>Keratitis patients without atopic disorders</i>				
2.1	Chronic keratitis, st.p. corneal ulcer	CB	none	negative
2.2	Acute keratitis, <i>Pseudomonas</i> infection	CB	none	negative
2.3	Acute keratitis, corneal ulcer, calcifications	CB	none	negative
2.4	Acute keratitis	CB	none	negative
2.5	Chronic keratitis, corneal scar	CB	none	negative
2.6	Acute keratitis, corneal graft failure	CB	none	negative
2.7	Chronic keratitis, corneal graft failure, retrocorneal membrane	CB	none	negative
2.8	Chronic keratitis, st.p. amniotic membrane	CB	none	negative
2.9	Acute keratitis (Lyell's syndrome), retrocorneal membrane	CB	none	negative

Corneal samples of 11 patients with a positive history of AD were analysed in terms of filaggrin expression in corneal and conjunctival specimens. As controls, 9 corneal buttons from keratitis patients without any history of atopic disorders were used. The diagnosis of AD was based on the criteria of Hanifin and Rajka [12]. CB = Corneal button; BSY = biopsy; AA = allergic asthma; FA = food allergy; st.p. = status post.

scale meta-analyses showed that up to 25% of all and up to 50% of severe AD patients carry one *FLG* mutation and that these patients, in addition, have a greater risk of multiple allergies, asthma, rhinitis, and skin infections [3–6]. In Europeans, two recurrent mutations (R501X and 2282del4) account for 80% of the total risk alleles, while there are many low-frequency variants in Asian populations [7].

Many AD patients suffer from severe chronic ocular surface disorders, indicating that AD leads to a complex immunological disturbance of the ocular surface, often involving the lid margin, the conjunctiva and the cornea. These can result in any combination of blepharitis, conjunctivitis and/or keratitis. Bacterial and viral superinfections can worsen the clinical course [8], resulting in punctate epithelial keratopathy, persistent epithelial defects, shield ulcers, and corneal vascularization [9, 10]. Interestingly, apart from the ocular surface complications, AD is also associated with keratoconus [11].

The association of AD with ocular surface disorders prompted us to speculate that common *FLG* mutations may be particularly prevalent in AD patients with ocular comorbidities. Therefore, we looked for the most common *FLG* mutations R501X and 2282del4 in corneal specimens with AD-associated changes and compared the filaggrin expression in those specimens with corneal specimens from keratitis patients without AD.

Material and Methods

Patients

Corneal buttons (n = 8) and biopsies (n = 3) from AD patients with ocular involvement and corneal buttons (n = 9) from non-atopic patients with a histological diagnosis of keratitis (5 cases of acute and 4 cases of chronic keratitis) were included in the study (table 1). Informed consent was received from all patients, and the study was approved by a local Research Ethics Committee. All specimens were collected in the Division of Ophthalmopathology

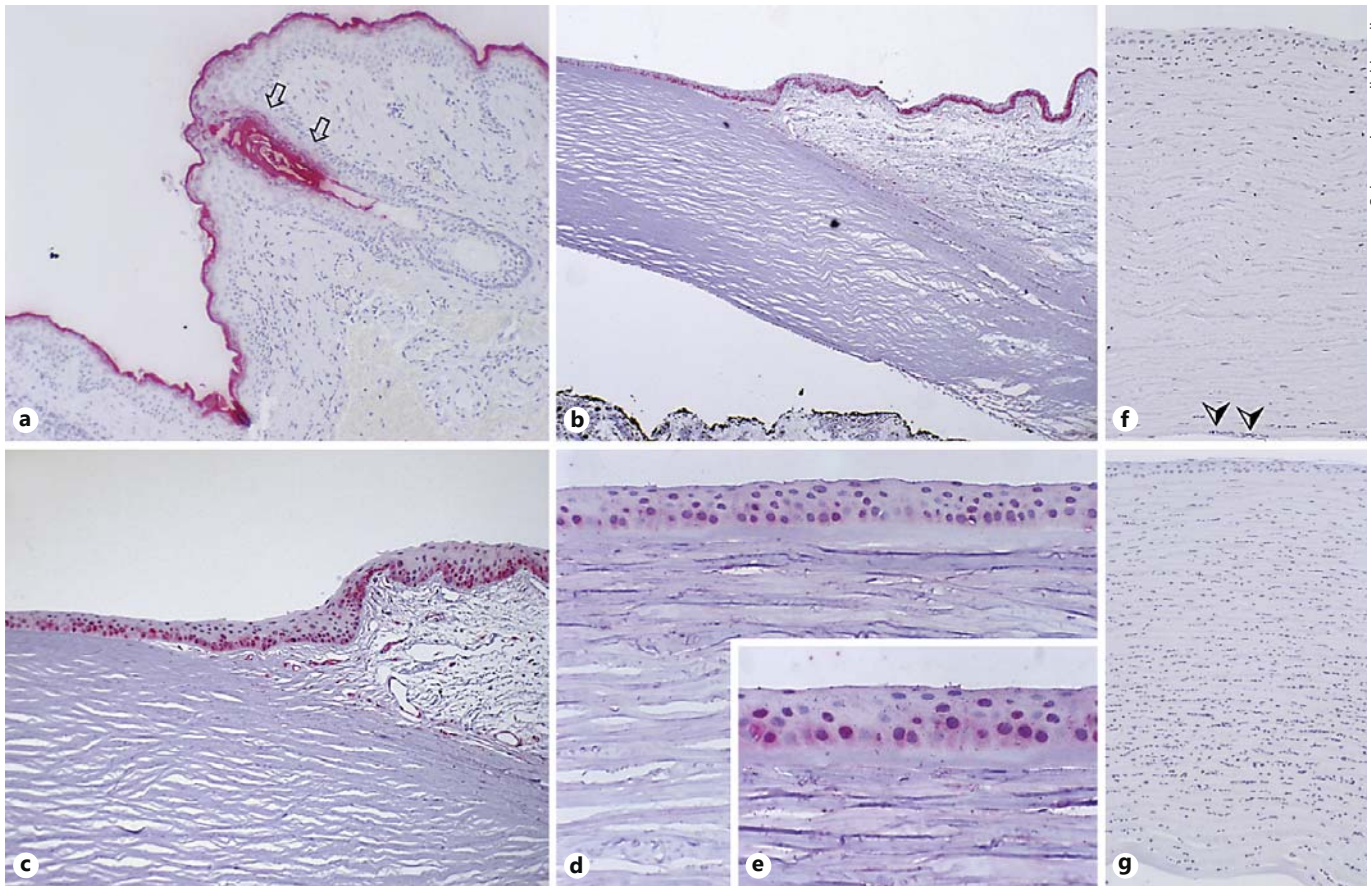

Fig. 1. Filaggrin expression in normal skin and corneal samples. Filaggrin expression in the skin (**a**), a normal conjunctival and a normal corneal specimen (**b**, **c**) were detected by IHC. In skin specimens, the staining for filaggrin was detected in the SC and hair follicle (arrows; **a**, $\times 40$). In ocular specimens, filaggrin was detected in the conjunctiva (**b**, $\times 40$; **c**, $\times 100$) and in the corneal epithelium (**d**, $\times 200$; **e**, $\times 400$). Higher resolution (**e**) of the corneal epithelium shows that filaggrin expression is more pronounced but not restricted to the nuclei of the basal cell layer. Filaggrin IHC was

also performed in atopic (**f**, $\times 100$) and non-atopic (**g**, $\times 100$) keratitis samples. The stroma in a keratitis sample (**f**) shows an infiltration of chronic inflammatory cells; an additional retrocorneal membrane (arrowheads) can be detected. In the case of acute keratitis due to a *Pseudomonas* infection (**g**) in a patient without AD, a massive acute stromal inflammatory infiltration can be discovered. Neither corneal specimen (**f**, **g**) shows positive staining for filaggrin.

of the University Eye Hospital Freiburg, Freiburg im Breisgau, Germany. The diagnosis of AD was based on the criteria of Hanifin and Rajka [12]; the ophthalmological diagnosis according to the patients' files was confirmed histologically.

Immunohistochemistry

Paraffin-embedded samples were prepared as reported previously [13]. For immunohistochemistry (IHC) against filaggrin, a mouse anti-human monoclonal antibody (IgG1 kappa, clone 15C10; Vector Laboratories, Burlingame, Calif., USA), a biotinylated secondary goat anti-mouse antibody (LSAB kit; Dako, Carpinteria, Calif., USA), streptavidin conjugated with horseradish peroxidase, and the substrate 3-amino-9-ethyl carbazole were used. Sections were also counterstained with Mayer's haematoxylin before analysis by light microscopy. Skin biopsies

($n = 3$) from patients without AD and normal postmortem corneoscleral specimens ($n = 6$) served as control samples. TrueBlue peroxidase substrate (KPL, Gaithersburg, Md., USA) was used in combination with mouse anti-human monoclonal anti-filaggrin antibodies (BioLogo, Kronshagen, Germany) to confirm the IHC results.

Molecular Genetic Analysis

DNA samples obtained from paraffin-embedded specimens were genotyped twice for R501X and 2282del4 using two different methods: the iPLEXTM method (Sequenom, San Diego, Calif., USA) by means of matrix-assisted laser desorption/ionization time-of-flight mass spectrometry and the TaqMan allelic discrimination method (Applied Biosystems, Foster City, Calif., USA), as described previously [14].

Results

Immunohistochemistry

As expected, the skin tissue displayed filaggrin expression in the SC (fig. 1a), whereas in the normal cornea, filaggrin expression was observed in the basal epithelial layer (fig. 1b–e) with rather pronounced nuclear staining (fig. 1e). In contrast, all other corneal specimens from AD patients did not display filaggrin staining (table 1; fig. 1f). Interestingly, the control specimens from keratitis patients without AD were also negative for filaggrin (fig. 1g).

Molecular Genetic Analysis

Genotyping of the *FLG* mutations R501X and 2282del4 revealed wild-type alleles in all samples from AD patients and in all non-atopic patients with keratitis.

Discussion

Filaggrin is a key epidermal protein important for the maintenance of skin barrier function. Interestingly, filaggrin is not only expressed in the skin but also in the corneal epithelium, but much less is known about its role here. As previously reported [15], we could confirm a positive expression of filaggrin in normal corneal epithelium, as well as in the SC of skin samples. Filaggrin was mainly expressed in the basal layers of corneal epithelium (fig. 1b–e) whereas it is expressed in the superficial layers of the epidermis (fig. 1a). This might already indicate a different function for filaggrin in the corneal epithelium than in the SC of the skin. Tong et al. [15] assumed that filaggrin plays a role in compensating ocular surface stress.

Since a common aetiology for ichthyosis vulgaris, AD and keratoconus is assumed, and filaggrin expression is altered in those diseases, we investigated its corneal expression in patients with AD and corneal diseases. We included a second group of corneal specimens from keratitis patients but without any clinical history of atopic diseases. None of the AD corneal or non-atopic keratitis samples showed any filaggrin expression. Therefore, we conclude that the lack of filaggrin expression in the ocular surface specimens from AD patients is most likely secondary, e.g. due to inflammation, no matter whether the inflammation is related to AD or a different aetiology. This assumption is supported by the fact that none of the AD patients were carriers of the common *FLG* mutations (R501X and 2282del4). Similar observations were also reported for clinically affected skin specimens from AD

patients without any of the known *FLG* mutations. These samples revealed a reduced or even missing filaggrin expression, which was suggested to be related to inflammatory processes [16]. The reason for the absent filaggrin expression is yet unclear. Potential explanations include (1) a reduced expression related to a (low-grade) inflammatory status in cases of keratitis, or (2) an enhanced proteolytic processing of filaggrin by up-regulated or activated proteases/caspases that degrade filaggrin. Activation of proteolytic enzymes such as kallikreins, e.g. KLK-5 or KLK-7, or caspases, e.g. caspase-14 [1], could be induced by inflammation. Furthermore, other rare *FLG* mutations might lead to a reduced expression of filaggrin, which may have been missed. However, this seems unlikely since the analysed mutations account for 80% of the total risk alleles [2–6].

In conclusion, corneal specimens from all analysed AD patients showed a lack of filaggrin expression independently of the two most common *FLG* mutations (R501X and 2282del4). The reduced filaggrin expression in the corneal epithelium was most likely a consequence of an ongoing inflammatory process, since non-atopic inflammatory corneal disorders displayed the same phenotype.

Acknowledgement

We would like to thank Mrs. Renate Buchen (Laboratory for Histology and Ophthalmopathology, University Eye Hospital Freiburg, Freiburg, Germany) for her excellent technical assistance and Prof. Dr. Peter Meyer (University Eye Hospital, Basel, Switzerland) for his valuable advice.

Disclosure Statement

The authors declare that they have no relevant conflicts of interest.

References

- 1 Hoste E, Kemperman P, Devos M, Denecker G, Kezic S, Yau N, Gilbert B, Lippens S, De Groote P, Roelandt R, Van Damme P, Gevaert K, Presland RB, Takahara H, Puppels G, Caspers P, Vandenabeele P, Declercq W: Caspase-14 is required for filaggrin degradation to natural moisturizing factors in the skin. *J Invest Dermatol* 2011;131:2233–2241.
- 2 Irvine AD, McLean WH, Leung DY: Filaggrin mutations associated with skin and allergic diseases. *N Engl J Med* 2011;365:1315–1327.

- 3 Rodriguez E, Baurecht H, Herberich E, Wagenpfeil S, Brown SJ, Cordell HJ, Irvine AD, Weidinger S: Meta-analysis of filaggrin polymorphisms in eczema and asthma: robust risk factors in atopic disease. *J Allergy Clin Immunol* 2009;123:1361–1370.e7.
- 4 Weidinger S, Illig T, Baurecht H, Irvine AD, Rodriguez E, Diaz-Lacava A, Klopp N, Wagenpfeil S, Zhao Y, Liao H, Lee SP, Palmer CN, Jenneck C, Maintz L, Hagemann T, Behrendt H, Ring J, Nothen MM, McLean WH, Novak N: Loss-of-function variations within the filaggrin gene predispose for atopic dermatitis with allergic sensitizations. *J Allergy Clin Immunol* 2006;118:214–219.
- 5 Weidinger S, O'Sullivan M, Illig T, Baurecht H, Depner M, Rodriguez E, Ruether A, Klopp N, Vogelberg C, Weiland SK, McLean WH, von Mutius E, Irvine AD, Kabesch M: Filaggrin mutations, atopic eczema, hay fever, and asthma in children. *J Allergy Clin Immunol* 2008;121:1203–1209.e1.
- 6 Gao PS, Rafaels NM, Hand T, Murray T, Boguniewicz M, Hata T, Schneider L, Hanifin JM, Gallo RL, Gao L, Beaty TH, Beck LA, Barnes KC, Leung DY: Filaggrin mutations that confer risk of atopic dermatitis confer greater risk for eczema herpeticum. *J Allergy Clin Immunol* 2009;124:507–513, 513.e1–e7.
- 7 Iwamoto S, Ebihara N, Hori K, Funaki T, Asada Y, Yokoi N, Inatomi T, Kawasaki S, Murakami A, Matsuda A: Filaggrin mutations are not associated with chronic allergic keratoconjunctivitis. *Br J Ophthalmol* 2012;96:1272–1273.
- 8 Easty D, Entwistle C, Funk A, Witcher J: Herpes simplex keratitis and keratoconus in the atopic patient. A clinical and immunological study. *Trans Ophthalmol Soc UK* 1975;95:267–276.
- 9 Foster CS, Calonge M: Atopic keratoconjunctivitis. *Ophthalmology* 1990;97:992–1000.
- 10 Tuft SJ, Kemeny DM, Dart JK, Buckley RJ: Clinical features of atopic keratoconjunctivitis. *Ophthalmology* 1991;98:150–158.
- 11 Droitcourt C, Touboul D, Ged C, Ezzedine K, Cario-Andre M, de Verneuil H, Colin J, Taieb A: A prospective study of filaggrin null mutations in keratoconus patients with or without atopic disorders. *Dermatology* 2011;222:336–341.
- 12 Hanifin J, Rajka G: Diagnostic features of atopic eczema. *Acta Derm Venereol (Stockh)* 1980;92:44–47.
- 13 Eberwein P, Hiss S, Auw-Haedrich C, Sundmacher R, Hauer K, Boehringer D, Meier P, Reinhard T: Epithelial marker expression in Salzmann nodular degeneration shows characteristics of limbal transient amplifying cells and alludes to an involvement of the epithelium in its pathogenesis. *Acta Ophthalmol* 2010;88:e184–e189.
- 14 Esparza-Gordillo J, Weidinger S, Folster-Holst R, Bauerfeind A, Ruschendorf F, Patone G, Rohde K, Marenholz I, Schulz F, Kerscher T, Hubner N, Wahn U, Schreiber S, Franke A, Vogler R, Heath S, Baurecht H, Novak N, Rodriguez E, Illig T, Lee-Kirsch MA, Ciechanowicz A, Kurek M, Piskackova T, Macek M, Lee YA, Ruether A: A common variant on chromosome 11q13 is associated with atopic dermatitis. *Nat Genet* 2009;41:596–601.
- 15 Tong L, Corrales RM, Chen Z, Villarreal AL, De Paiva CS, Beuerman R, Li DQ, Pflugfelder SC: Expression and regulation of cornified envelope proteins in human corneal epithelium. *Invest Ophthalmol Vis Sci* 2006;47:1938–1946.
- 16 Howell MD, Kim BE, Gao P, Grant AV, Boguniewicz M, De Benedetto A, Schneider L, Beck LA, Barnes KC, Leung DY: Cytokine modulation of atopic dermatitis filaggrin skin expression. *J Allergy Clin Immunol* 2007;120:150–155.