

ORIGINAL ARTICLE



Robot-assisted scaffold implantation and two-stage flap raising of the greater omentum for reconstruction of the facial skeleton: Description of a novel technique

Hendrik Naujokat¹ | Johannes Spille¹  | Robert Bergholz² | Henning Wieker¹ | Jan-Tobias Weitkamp¹ | Jörg Wiltfang¹

¹Department of Oral and Maxillofacial Surgery, University Hospital of Schleswig-Holstein, Campus Kiel, Kiel, Germany

²Department of General Visceral, Thoracic, Transplant and Pediatric Surgery, University Hospital of Schleswig-Holstein, Campus Kiel, Kiel, Germany

Correspondence

Hendrik Naujokat, Department of Oral and Maxillofacial Surgery, University Hospital of Schleswig-Holstein, Campus Kiel, Arnold-Heller-Straße 3, 24105 Kiel, Germany.
Email: Hendrik.naujokat@uksh.de

Funding information

Federal Ministry of Education and Research (VIP+Validierungsförderung), Grant/Award Number: 03VP07631
Open access funding enabled and organized by Projekt DEAL.

Abstract

Background: Bone regeneration in the greater omentum is a promising strategy in facial skeleton reconstruction. This feasibility-study aims to perform robot-assisted scaffold implantation and second-stage flap raising.

Methods: Firstly, scaffolds were implanted into the greater omentum using the da Vinci Xi surgical system or conventional technique in five miniature pigs, respectively. After 3 months a free flap including the gastrocolic vascular pedicle was harvested and procedures were evaluated.

Results: The average operation time was 59.2 min for open surgery and 73.8 min for robot-assisted surgery. The average incision length of open surgery was 11.6 cm. Both techniques led to successful scaffold implantation without any complication. In all cases the scaffolds were integrated as intended and resulted in bone formation.

Conclusions: Current study demonstrated that the implantation of scaffolds into the greater omentum and flap harvesting using da Vinci Xi surgical system is a promising minimally-invasive approach in regenerative surgery.

KEYWORDS

free flaps, greater omentum, open surgery, robot-assisted surgery, scaffold-based bone regeneration

1 | INTRODUCTION

The standard of care in facial skeleton reconstruction after ablative oncological treatment or jaw bone osteonecrosis secondary to radiation, antiresorptive medication or severe infection is the use of autologous microvascular bone grafts from the fibula, scapula or iliac crest.¹ Autogenous bone harvesting is associated with a risk of donor site morbidity like instability and deformity, muscle weakness and functional limitations.² Moreover, as the facial skeleton presents a

complex three-dimensional anatomy, the shape and extend of bone grafts are insufficient in many cases.³

In recent decades, many approaches to bone cultivation and ectopic endocultivation of bone flaps have been developed as an alternative approach - also to reduce the morbidity of existing therapies.⁴⁻⁶ The reconstruction by endocultivation using 3-dimensional (3D)-printed scaffolds in the greater omentum is a very promising approach in defect-specific bone tissue regeneration.⁷ This approach is based on tissue engineering strategies aiming

Hendrik Naujokat and Johannes Spille contributed equally to this work.

This is an open access article under the terms of the Creative Commons Attribution License, which permits use, distribution and reproduction in any medium, provided the original work is properly cited.

© 2022 The Authors. The International Journal of Medical Robotics and Computer Assisted Surgery published by John Wiley & Sons Ltd.



patient-specific bone reconstruction.⁸ In this context, it has not been conclusively clarified in which surgical concept the scaffolds should be implanted into the situs as well as second step flap-harvesting.

The greater omentum is a highly vascularised tissue which enables excellent regenerative potential. It has already been established as a free graft for covering large and complicated soft tissue defects in head and neck surgery.⁹ Furthermore, the omentum is rich in growth factors and progenitor cells, which enables sufficient proliferation and differentiation reactions whereby scaffolds could be suitable for autologous recellularization and implant in reconstructive surgery.¹⁰ Harvesting the omentum is not associated with any functional deficit; however, open surgery as well as extensive laparotomy results in postoperative morbidity. Robot-assisted surgery is a modern minimally invasive surgical procedure that allows reduction of morbidity through the minimally invasive approach with at the same time excellent optical representation of the surgical field with high-resolution 3D view.¹¹

The aim of this study was to evaluate if robot-assisted surgery provides an advantage in the surgical management of scaffolds implantation into the greater omentum and second-step flap raising in facial skeleton reconstruction in regenerative medicine compared to open surgery.

2 | MATERIALS AND METHODS

2.1 | Study design

The study protocol was approved by the Ministry of Energiewende, Landwirtschaft, Umwelt, Natur und Digitalisierung Schleswig-Holstein No. V 242 – 75139/2020 (100-11/20). In total, $n = 10$ female skeletally mature minipigs were operated: 18 months old, mean bodyweight 41 kg (min. 38 kg, max. 43 kg) (Ellegaard Göttingen Minipigs A/S, Dalmose, Denmark). Five pigs underwent open surgery and five robot-assisted surgery. All operations were performed by one experienced surgical team (Hendrik Naujokat and Robert Bergholz). Outcome parameters were: successful scaffold implantation, procedure time, cutting length and objective recovery time of the pigs. At the second stage procedure the main outcome parameter was successful flap raising including development of a sufficient vascular pedicle.

Recovery of the animals was assessed twice a day by a calibrated team of a veterinarian, an animal keeper and a surgeon based on a preoperative defined score sheet which covered four items: bodyweight, general health status, behaviour, evaluation of the surgical site. A score <5 indicates no, 5–10 low, 11–20 middle and >20 a high burden to animal welfare (Figure 1).

In each animal two scaffolds were implanted into the greater omentum. The scaffolds were of a cylindrical form with a height of 10 mm and a diameter of 12 mm and were additively manufactured out of zirconium-oxide and tricalcium phosphate. Immediately before implantation the scaffolds were loaded in accordance to established protocols^{7,8}. One scaffold was infiltrated with a collagen gel (RatCol® Rat Tail Collagen for 3D Hydrogels, Advanced Biomatrix, San Diego,

California), the other one with the same collagen gel enriched with 250 µg rhBMP-2 (*E. coli* derived, Creative Biomart, Shirley, New York) and wrapped by an autogenous periosteum transplant from the forehead (Figure 2).

The general anaesthesia was performed by veterinarians from Christian-Albrechts-University. Intraoperatively, the pigs received 50 mg/kg metamizole i. v. in addition to local anaesthesia as pain medication. Postoperatively, oral pain medication was continued with carprofen (Rimadyl®) 4 mg/kg for 5 days. The suture material used was Vicryl™ 2-0 (Ethicon Inc., Raritan, New Jersey) and Resolon® 2-0 (Resorba®, Nürnberg, Germany). Infection control was realized by administration of amoxicillin for 5 days. The sutures were removed 14 days postoperatively during follow-up. The entire study and all operations were performed by an experienced interdisciplinary team, whereby a fair treatment in all cases was ensured.

2.2 | Robot-assisted surgery

In this study a da Vinci Xi® surgical system in the Kurt-Semm-centre for laparoscopic and robot-assisted surgery at the university hospital of Schleswig-Holstein, Campus Kiel was used (Intuitive Surgical Inc., Sunnyvale, CA, USA). The animals were placed supine in foot-deep position and the robot installed on the right-hand side (Figure 3). Three arms were placed along the midline of the upper abdomen using the 8 mm trocars. The 30° videoscope was placed in the middle trocar, the instruments used were Cadieere Forceps (Part number 471049) and a Large SutureCut needle driver (Part number 471296). An additional 15 mm trocar was installed on the left upper abdomen for scaffold insertion (COR 37, Applied medical, Rancho Santa Margarita, CA, USA). The pneumoperitoneum was established with carbon dioxide insufflation with 10 mmHg pressure and a flow of 20 L/min. For scaffold implantation the greater omentum was mobilised and explored for blood vessels. The scaffolds were placed distally to the gastroepiploic vessels (the position influences the length of the vascular pedicle), wrapped by the omentum tissue and secured with resorbable sutures. In the end, the omentum was returned to its natural position and the wound closure was performed in layers (Figure 4).

After 3 months re-entry was performed via the same surgical access for flap raising. Firstly, the intra-abdominal situs was examined regarding adhesions, inflammatory changes, and organ injuries. A free flap was designed including the scaffolds with adjacent omentum tissue, large calibre gastroepiploic vessels and the gastroduodenal vascular pedicle. The greater omentum was detached using a monopolar curved scissors (Part number 470179). The right gastroduodenal vessels were dissected along the outer curvature of the stomach to a sufficient length of at least 8 cm for potential microvascular anastomosis at the recipient site. Side-branches were ligated using the medium clip applier (Part number 470327) and the vascular pedicle was cut. The flap was harvested using an endocatch bag (CD001, Applied medical, Rancho Santa Margarita, CA, USA) that was retracted through the 15 mm trocar-incision. Finally, the animals were euthanised via injection of 60 mg/kg pentobarbital.



Observation	Scoring points
I. Body weight (related to starting point) <ul style="list-style-type: none"> unaffected or increase reduction > 10% reduction > 20% 	0 10 20
II. General condition <ul style="list-style-type: none"> animal generally healthy and alert, movement and respiration relaxed, body orifices clean, eyes shining, animal stands up on its own animal lying down most time, slowed movement, relieving posture such as kyphosis, breathing rapid, body orifices dirty, dull eyes sepsis, dehydration, animal cannot stand up, convulsions, loud breathing noises, moaning; body temperature reduced or fever (internal body temperature below 38.3 or above 39.5 °C); shivering, opened sebaceous glands in the dorsal line, increased secretion, body orifices heavily dirty 	0 5 20
III. Spontaneous behaviour <ul style="list-style-type: none"> normal behaviour (sleeping, touch response, curiosity, relates to the environment, social contacts, eating and drinking, relaxation) reduced relation to the environment, defensiveness restlessness, apathy, stereotypes or hyperkinetics aggressiveness, coordination disorders (shaky movements and unsteady gait), self-inflicted wound 	0 5 10 20
IV. Feeding und drinking behaviour <ul style="list-style-type: none"> regular eating, regular drinking, no weight loss temporary lack of eating and drinking (up to 12 h) temporary lack of eating and drinking (up to 8 - 24 h) refusal to eat and/or drink for 24h - 36h refusal to eat and/or drink for > 36h 	0 5 10 15 20
V. Other study-specific criteria <ul style="list-style-type: none"> wounds dry, no inflammation, no pain symptoms, no sensitive to touch the wound low pain symptoms, slight sensitivity to touch the wound, no inflammation symptoms moderate pain symptoms, sensitivity to touch the wound, slight inflammation symptoms of the wound such as redness, swelling, hyperthermia, little clear secretion coming out of wounds higher degree of pain symptoms, significant sensitivity to touch and/or aggressive behaviour or extreme avoidance behaviour when touching the wound, strong inflammation symptoms of the wound such as purulent secretion non-treatable complications such as extreme wound healing disorders, gaping wound edges with dehiscence extending into the depths, persistent pain that cannot be alleviated 	0 5 10 15 20
Evaluation, measures	Total points
<ul style="list-style-type: none"> no distress low distress: <ul style="list-style-type: none"> → observation interval daily, initiate supportive measures (heat lamp, liquid feeding) moderate distress: <ul style="list-style-type: none"> → veterinary examination, medical care (analgesia, antibiotic, infusion); if intervention is longer than 72h, distress is considered as high grade high-grade distress: <ul style="list-style-type: none"> → the veterinarian and the animal welfare officer have to be contacted; if necessary, abort and euthanize the animal 	0 5-10 11-20 >20

FIGURE 1 Score sheet to determine the animal objective recovery after the first operation

2.3 | Open surgery

In conventional surgery the minipigs were placed in supine position and the greater omentum was accessed via a medial laparotomy at the upper abdomen with a safety distance of at least 2 cm to the xyphoid. The procedures for scaffold implantation (mobilising the omentum, placing the scaffolds, fixating the scaffolds) as well as harvesting the free flap

were performed analogue to the protocol described above (Figure 5).

2.4 | Statistical analysis

Statistical analyses were performed using SPSS (IBM®, Ehningen, Germany). Normally distributed and non-normally distributed

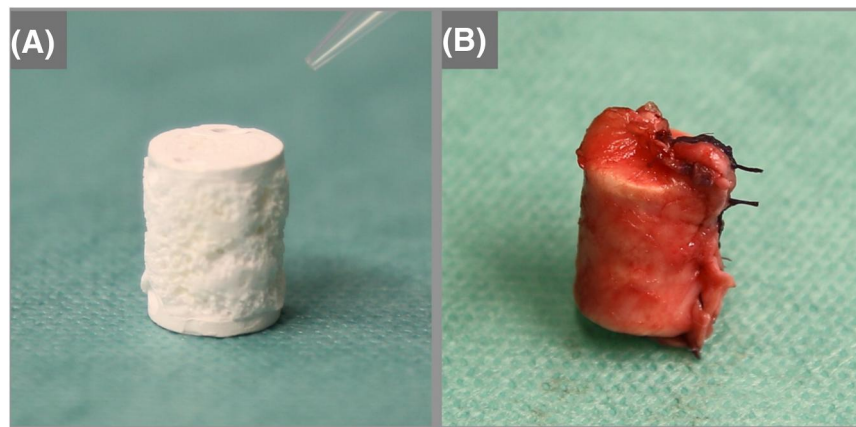

FIGURE 2 The scaffolds were additively manufactured out of zirconium-oxide and tricalcium phosphate with a cylindrical form with a height of 10 mm and a diameter of 12 mm. On the left an unloaded scaffold (A) and after loading and wrapping with the periosteum transplant (B)

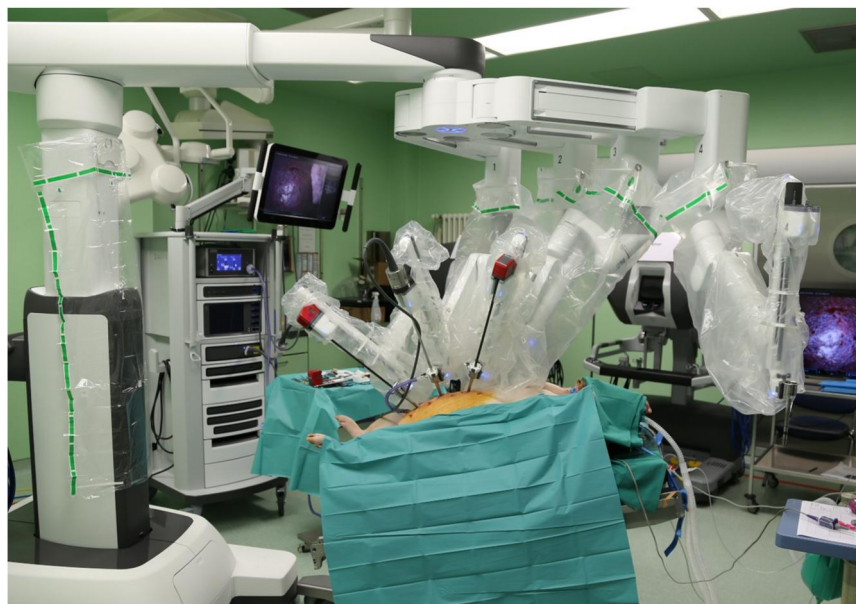

FIGURE 3 The animals were placed supine in foot-deep position and the robot installed on the right-hand side. Three arms were placed along the midline of the upper abdomen with the camera in the middle trocar

continuous variables were expressed as mean (\pm SD), categorical data was presented as total counts. The ratio of surgery time as well as the cutting length and objective recovery time of the pigs were calculated. The relation between variables were evaluated by sample *t*-test. Associations were considered statistically significant when the *p* value was <0.05 .

3 | RESULTS

All operations, open as well as robot-assisted, could be performed successful without any relevant complications. In both procedures the overview on the surgical field and atraumatic mobilisation of the greater omentum, mainly attached at the greater curvature of the stomach, was easily possible. The insertion of the scaffold, wrapped with the periosteum transplant, could be performed via the additional trocar with the help of an endoscopic grasper. The placement and fixation into the omentum were possible as intended in both accesses. No blood loss worth mentioning was observed in any case.

3.1 | Surgery time and cutting length

The incision-suture-times of the single procedures are presented in Figure 6. The average operation time was 59.2 min for open surgery (± 1.3 min) and 73.8 min for robot-assisted surgery (± 6.9 min). Statistically, there was no significant difference ($p = 0.097$). The average incision length of open surgery was 11.6 cm (± 0.54 cm, min. 10 cm, max. 13 cm). The incision length of robot-assisted surgery was defined by the count and diameter of the trocars: 3×8 mm and 1×1 mm.

3.2 | Objective recovery time

The evaluation was performed with the developed score sheet for objective recovery after the first operation. Assessments on the first postsurgical day showed a score of 17 for the open surgery group and 16 for the animals treated by robot-assisted surgery. There was no animal that presented high burden, independent of any treatment

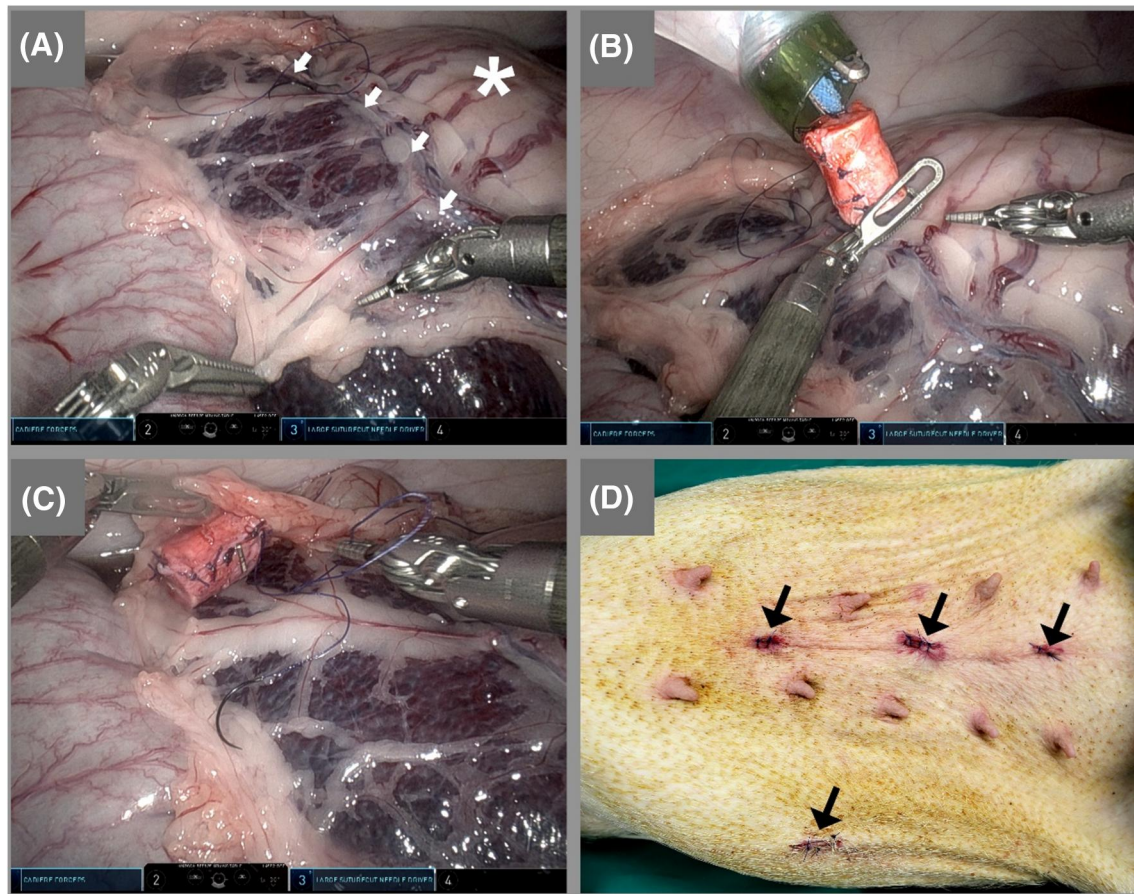

FIGURE 4 Robot-assisted scaffold implantation. The greater omentum was mobilised and evaluated for gastroepiploic vessels. The stomach is marked by the asterisk and the gastrointestinal vessels by the white arrows (A). The loaded scaffolds were inserted by the 15 mm trocar on the left abdominal wall (B), wrapped into the omentum and fixated by resorbable sutures (C). Detail-view on the abdomen with the sutured accesses: three in the midline and one on the left upper left abdomen (D)

group. At the second day all animals presented timely recovery with a score of 8 (open surgery) and 5 (robot-assisted surgery) and averages below 5 at the third day. No further intervention than the planned pain medication was necessary.

3.3 | Flap raising

The surgical access for second stage flap raising was performed via the same access that the first stage. Exploration of the abdominal cavity did not reveal any adhesions, inflammatory change or organ lesion after scaffold-implantation. In all cases the scaffolds were located in the greater omentum as implanted, completely integrated and covered by tissue presenting a lot of macroscopically visible vessels and a smooth and remodelled surface. The histological investigation of bone formation inside the scaffolds and biocompatibility of the adjacent tissue were not subject of this study, as the two different methods of implantation had no influence on these parameters. Using the robot-assisted instruments, soft tissue preparation to outline the intended free flap was successful using the monopolar scissors. The development of the vascular pedicle along

the greater curvature of the stomach was possible without harming the gastric wall, using the scissors for blunt dissection and clips for ligation of the side branches. However, the clips used in this study were relatively bulky compared to the titanium clips used in open surgery. After preparation of a vascular pedicle of clinically sufficient length the vein was cut first. The venous blood flow did indicate sufficient arterial perfusion and circulation of the flap. The length of the vascular pedicles was between 12 and 16 cm, independent of the surgical procedure, and the diameter of the vessels was from 2.8 to 3.4 mm. Evacuation of the robot-assisted harvested free flap was possible minimally invasive by the endocatch bag without impairing the flap (Figure 7).

4 | DISCUSSION

Minimally invasive surgery has widely demonstrated its benefits in terms of shortened recovery and morbidity regarding abdominal operations. Initial disadvantages as limited manoeuvrability, the presence of rigid instruments and a restricted field of view have been overcome.¹² The da Vinci system was originally used in

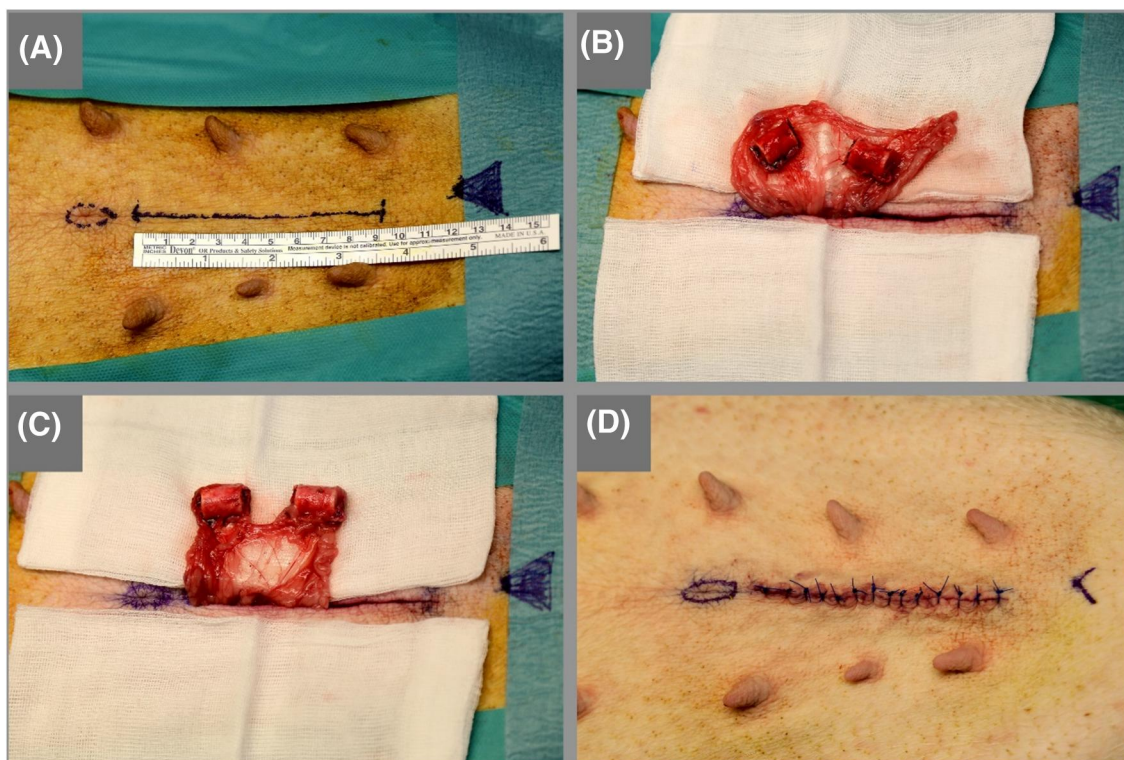

FIGURE 5 Open access scaffold implantation Marking the median laparotomy on a length of 9.5 cm at the upper abdomen between the navel (encircled) and the xyphoid marked by the triangle (A). The greater omentum was mobilised and the scaffold placed distally to the gastroepiploic vessels (B), wrapped and secured by resorbable sutures (C). Final view after multilayer wound closure (D)

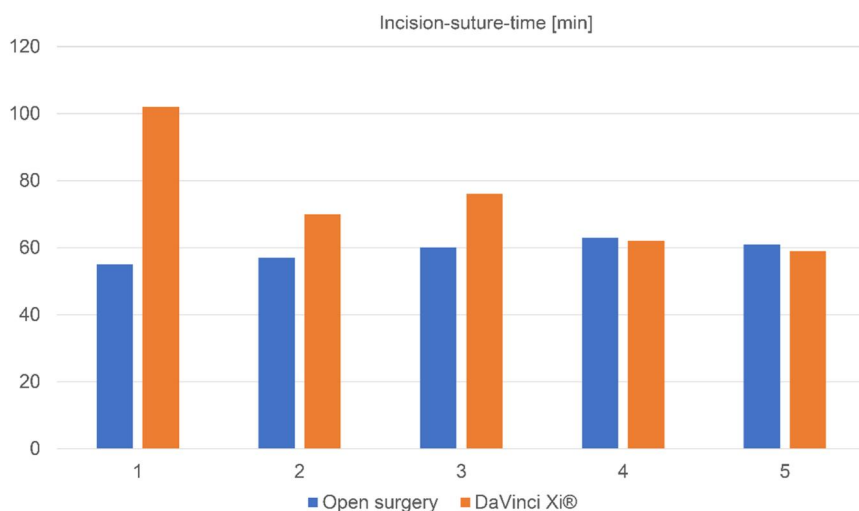

FIGURE 6 Distribution of incision-suture-times in open and robot-assisted surgery. The duration for open surgery was nearly constant while in robot-assisted surgery the duration decreases with increasing number of procedures

abdominal and urological surgery and allows a 3D magnified vision through a binocular stereoscopic endoscope, higher degree of freedom of the instruments and movability of the robot arms in various angles even within confined spaces.¹³ Therefore, application of robot-assisted surgery has been extended to various surgical disciplines and indications.¹⁴ To the best of our knowledge, this study is the world-first report on scaffold implantation into the greater omentum for bone tissue engineering and flap raising using robot-assisted surgery.

Nonetheless, robotic surgery is also seen as a challenge and potential risk in the surgical field. It needs a lot of surgical experience and expertise and should not be underestimated. There must always be the possibility to treat the patient in open surgery and to deal with complications.¹⁵ Azadi et al. reported that there are various training curricula, virtual reality simulators and other robotic training tools developed to enhance robotic surgical education and improve surgical skills.¹⁶ Additionally, docking time is a limiting time factor which improves with increasing experience of the surgical team.¹⁷ In

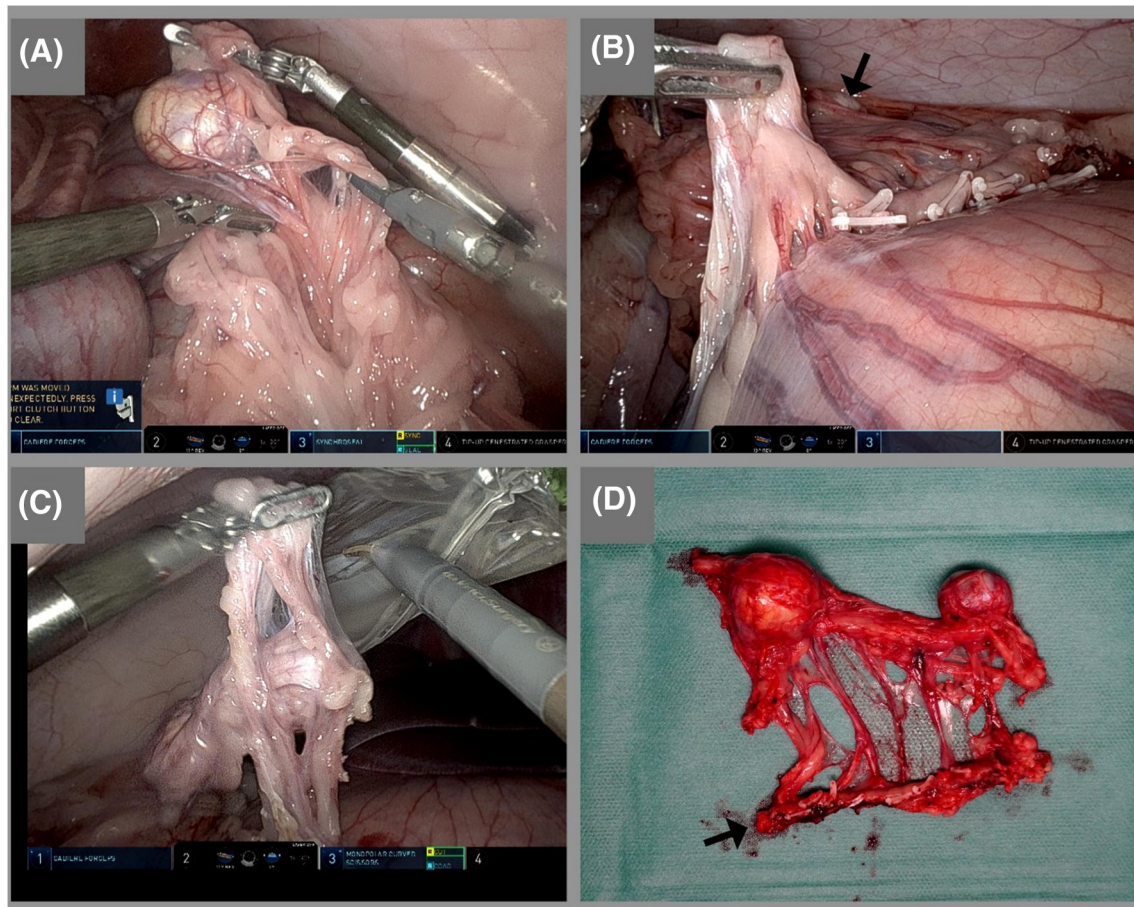

FIGURE 7 Robot-assisted flap raising. The scaffold is well integrated and the remodelled omentum contains a lot of macroscopically visible vessels on the scaffold-surface (A). Stepwise development of the vascular pedicle by preparation of the gastroepiploic vessels along the greater curvature of the stomach. The gastroepiploic pedicle as well as side branches are bluntly prepared and then clipped. One of the scaffolds is marked by the arrow (B). After complete development of the free flap harvesting was realized using an endocatch bag (C). Final view on the free flap consisting of the two well-integrated scaffolds, gastroepiploic vessels in the omentum tissue and the vascular pedicle. The arrow marks the place where the pedicle was cut and prepared for anastomosis in facial skeleton reconstruction (D)

our study it was obvious that the duration of the whole surgical procedure using the da Vinci system was similar to that of conventional surgery after the learning curve. Moreover, it is described that robotic surgery can have a shorter learning curve than laparoscopy.¹⁸ This enables many surgeons to perform laparoscopic approaches to complex procedures, if they would otherwise prefer open surgery and to ensure all patients the best operative treatment.¹⁹

In some cases, surgical complications are detected only post-operatively, which increases the mortality and the risk for surgical malpractice.²⁰ In this study, no organ injuries, adhesions, or other surgical complications were detected while second-stage procedure for both surgical modalities. Nevertheless, advantages of the robot-assisted surgery as tremor reduction, image magnification, and a stable camera platform lead to less tissue trauma and lower intra-operative blood loss, enable early bowel movements in abdominal surgery, faster mobilisation as well as reduced pain. Minimally invasive approaches have the potential to overcome complications like prolonged wound healing, wound dehiscence and extensive scarring observed in conventional open surgery.^{21–23}

Moreover, a multitude of studies described a shorter recovery time and a reduction of length of hospital stay as advantages of the robotic surgery especially in elderly patients.^{24,25} Usually, patients with oral cancer are elderly patients, undergoing extensive surgery and reconstruction, which is associated with high morbidity and mortality.²⁶ After implantation of the scaffolds, the minipigs showed an objectively shorter recovery time, although the animals were active again in both surgical procedures on the second postoperative day. Reduces morbidity is the main reason why the robotic-assisted surgery could be a helpful addition in treatment of patients with an oral tumour needing a bone graft for reconstruction, as conventional procedures are associated with extensive invasiveness, surgical morbidity and a high risk for complications.

It is also obvious that results obtained from animal studies could differ from clinical applications. Therefore, intraoperative complications, postoperative patients' satisfaction and long-term clinical results should be furtherly assessed.

The greater omentum has been established as a suitable organ in vivo bone regeneration and scaffolds-vascularisation for



reconstruction of the facial skeleton. In the first human cases our group has implanted a titanium mesh filled with hydroxyapatite blocks loaded with bone marrow aspirate and bone morphogenetic protein-2, bone formation has been monitored by SPECT-CT and transplantation to the mandible was performed 3 month later. In this open procedure the upper laparotomy enabled good surgical access to the omentum without impairing adjacent organs, but the patient suffered from some morbidity at the first postsurgical days.²⁷ In these cases, the length of the laparotomy was more than 20 cm. The average length in this animal study was 11.6 cm. Robot-assisted surgery allow minimally invasive access and aesthetic favourable outcomes by small incisions and hiding scars in skin-wrinkles or in the navel. On the other hand, minimally invasive approaches limit the size of the scaffolds possible to implant and to harvest. In our study the scaffolds had a cylindric shape that passed through the 15 mm trocar. Flap harvesting was not possible through the trocar, but through the same incision which had to be dilated only with minimal extend. To engineer a bone flap of a clinically relevant dimension, for example, for a mandibular segmental defect of 7 cm length with a more complex 3D shape, some scaffold-modifications would be needed to allow robot-assisted surgery: With the extent mentioned before, it would be desirable to disassemble the entire construct into several segments so that the corresponding scaffolds are implanted one after the other in a certain sort-order through minimally invasive trocars.²⁸ In the second-step the flap would be prepared as one piece (multiple scaffolds connected by vascularised omentum) and harvested through a small access like a string of beads (e.g. using an endocatch bag) and the entire construct would first be assembled extra-abdominal. This multi-segment approach for bigger bone flaps for reconstruction of the facial skeleton is no longer a problem with today's CAD/CAM technologies. This animal study is a promising proof of concept that robot-assisted implantation (of more than one scaffold) is a helpful addition to current practice of bone regeneration in the greater omentum due to its minimally invasive approach.

5 | CONCLUSION

Despite its limitations, the current study showed that implantation of scaffolds into the greater omentum and second-step flap raising using da Vinci Xi system could be a feasible option. Bone tissue regeneration could benefit of robot-assisted surgery regarding surgical outcome, aesthetics, faster mobilisation, shorter hospital stays as well as reducing morbidity. However, further studies are needed to solve the challenge of engineered bone flaps of greater dimensions and the minimally invasive accesses.

ACKNOWLEDGEMENTS

We would like to thank the Kurt-Semm-centre for laparoscopic and robot-assisted surgery at the university hospital of Schleswig-Holstein, Campus Kiel and Intuitive Surgical Inc. for providing access to the da Vinci Xi system and instruments for the purpose of the study. Information provided in this study report is based on the

authors' own experiences and is not sponsored by Intuitive. This research was funded by the Federal Ministry of Education and Research (VIP + Validierungsförderung), grant number 03VP07631. Robert Bergholz is a stockholder of TITAN Medical and Asensus Medical, two competing robotic companies.

Open access funding enabled and organized by Projekt DEAL.

CONFLICT OF INTEREST

The author declares that there is no conflict of interest that could be perceived as prejudicing the impartiality of the research reported.

DATA AVAILABILITY STATEMENT

The data that support the findings of this study are available on request from the corresponding author. The data are not publicly available due to privacy or ethical restrictions.

ORCID

Johannes Spille  <https://orcid.org/0000-0002-6785-2676>

REFERENCES

1. Wilkman T, Apajalahti S, Wilkman E, Tornwall J, Lassus P. A comparison of bone resorption over time: an analysis of the free scapular, iliac crest, and fibular microvascular flaps in mandibular reconstruction. *J Oral Maxillofac Surg.* 2017;75(3):616-621. <https://doi.org/10.1016/j.joms.2016.09.009>
2. Hennocq Q, Khonsari RH, Vacher C, Nicol P. Twelve-year experience in mandibular reconstruction using osteo-muscular dorsal scapular pedicled flaps. *J Plast Reconstr Aesthet Surg.* 2021;74(2):259-267. <https://doi.org/10.1016/j.bjps.2020.08.124>
3. Jie B, Yao B, Li R, An J, Zhang Y, He Y. Post-traumatic maxillofacial reconstruction with vascularized flaps and digital techniques: 10-year experience. *Int J Oral Maxillofac Surg.* 2020;49(11):1408-1415. <https://doi.org/10.1016/j.ijom.2020.04.012>
4. Birkenfeld F, Sengebusch A, Volschow C, Moller B, Naujokat H, Wiltfang J. Scaffold implantation in the omentum majus of rabbits for new bone formation. *J Craniomaxillofac Surg.* 2019;47(8):1274-1279. <https://doi.org/10.1016/j.jcms.2019.04.002>
5. Beck-Broichsitter BE, Becker ST, Seitz H, Wiltfang J, Warnke PH. Endocultivation: histomorphological effects of repetitive rhBMP-2 application into prefabricated hydroxyapatite scaffolds at extra-skeletal sites. *J Craniomaxillofac Surg.* 2015;43(6):981-988. <https://doi.org/10.1016/j.jcms.2015.03.038>
6. Warnke PH, Wiltfang J, Springer I, et al. Man as living bioreactor: fate of an exogenously prepared customized tissue-engineered mandible. *Biomaterials.* 2006;27(17):3163-3167. <https://doi.org/10.1016/j.biomaterials.2006.01.050>
7. Naujokat H, Loger K, Schulz J, Acil Y, Wiltfang J. Bone tissue engineering in the greater omentum with computer-aided design/computer-aided manufacturing scaffolds is enhanced by a periosteum transplant. *Regen Med.* 2020;15(11):2297-2309. <https://doi.org/10.2217/rme-2020-0115>
8. Naujokat H, Lipp M, Acil Y, et al. Bone tissue engineering in the greater omentum is enhanced by a periosteal transplant in a miniature pig model. *Regen Med.* 2019;14(2):127-138. <https://doi.org/10.2217/rme-2018-0031>
9. Patel RS, Makitie AA, Goldstein DP, et al. Morbidity and functional outcomes following gastro-omental free flap reconstruction of circumferential pharyngeal defects. *Head Neck.* 2009;31(5):655-663. <https://doi.org/10.1002/hed.21016>
10. Porzionato A, Sfriso MM, Macchi V, et al. Decellularized omentum as novel biologic scaffold for reconstructive surgery and regenerative



- medicine. *Eur J Histochem*. 2013;57(1):e4. <https://doi.org/10.4081/ejh.2013.e4>
11. Ozkan O, Ozkan O, Cinpolat A, Arici C, Bektas G, Can Ubur M. Robotic harvesting of the omental flap: a case report and mini-review of the use of robots in reconstructive surgery. *J Robot Surg*. 2019;13(4):539-543. <https://doi.org/10.1007/s11701-019-00949-8>
 12. Giannone F, Felli E, Cherkaoui Z, Mascagni P, Pessaux P. Augmented reality and image-guided robotic liver surgery. *Cancers (Basel)*. 2021;13(24). <https://doi.org/10.3390/cancers13246268>
 13. Park YM, Choi EC, Kim SH, Koh YW. Recent progress of robotic head and neck surgery using a flexible single port robotic system. *J Robot Surg*. 2021;16(2):353-360. <https://doi.org/10.1007/s11701-021-01221-8>
 14. Bergholz R, Botden S, Verweij J, et al. Evaluation of a new robotic-assisted laparoscopic surgical system for procedures in small cavities. *J Robot Surg*. 2020;14(1):191-197. <https://doi.org/10.1007/s11701-019-00961-y>
 15. Costello DM, Huntington I, Burke G, et al. A review of simulation training and new 3D computer-generated synthetic organs for robotic surgery education. *J Robot Surg*. 2021. <https://doi.org/10.1007/s11701-021-01302-8>
 16. Azadi S, Green IC, Arnold A, Truong M, Potts J, Martino MA. Robotic surgery: the impact of simulation and other innovative platforms on performance and training. *J Minim Invasive Gynecol*. 2021;28(3):490-495. <https://doi.org/10.1016/j.jmig.2020.12.001>
 17. Rajanbabu A, Patel V, Anandita A, Burde K, Appukuttan A. An analysis of operating time over the years for robotic-assisted surgery in gynecology and gynecologic oncology. *J Robot Surg*. 2021;15(2):215-219. <https://doi.org/10.1007/s11701-020-01094-3>
 18. Ind T, Laios A, Hacking M, Nobbenhuis M. A comparison of operative outcomes between standard and robotic laparoscopic surgery for endometrial cancer: a systematic review and meta-analysis. *Int J Med Robot*. 2017;13(4):e1851. <https://doi.org/10.1002/rcs.1851>
 19. Marcus HJ, Hughes-Hallett A, Payne CJ, et al. Trends in the diffusion of robotic surgery: a retrospective observational study. *Int J Med Robot*. 2017;13(4):e1870. <https://doi.org/10.1002/rcs.1870>
 20. Watrowski R, Kostov S, Alkatout I. Complications in laparoscopic and robotic-assisted surgery: definitions, classifications, incidence and risk factors - an up-to-date review. *Wideochir Inne Tech Maloinwazyjne*. 2021;16(3):501-525. <https://doi.org/10.5114/wiitm.2021.108800>
 21. Sivathondan PC, Jayne DG. The role of robotics in colorectal surgery. *Ann R Coll Surg Engl*. 2018;100(Suppl 7):42-53. <https://doi.org/10.1308/rcsann.supp2.42>
 22. Lefor AK. Robotic and laparoscopic surgery of the pancreas: an historical review. *BMC Biomed Eng*. 2019;1:2. <https://doi.org/10.1186/s42490-019-0001-4>
 23. Garbarino GM, Costa G, Frezza B, et al. Robotic versus open oncological gastric surgery in the elderly: a propensity score-matched analysis. *J Robot Surg*. 2021;15(5):741-749. <https://doi.org/10.1007/s11701-020-01168-2>
 24. Palomba G, Dinuzzi VP, Capuano M, et al. Robotic versus laparoscopic colorectal surgery in elderly patients in terms of recovery time: a monocentric experience. *J Robot Surg*. 2021. <https://doi.org/10.1007/s11701-021-01332-2>
 25. Buchs NC, Addeo P, Bianco FM, Ayloo S, Elli EF, Giulianotti PC. Safety of robotic general surgery in elderly patients. *J Robot Surg*. 2010;4(2):91-98. <https://doi.org/10.1007/s11701-010-0191-1>
 26. Hertrampf K, Pritzkeleit R, Baumann E, Wiltfang J, Wenz HJ, Waldmann A. Oral cancer awareness campaign in Northern Germany: first positive trends in incidence and tumour stages. *J Cancer Res Clin Oncol*. 2020;146(10):2489-2496. <https://doi.org/10.1007/s00432-020-03305-8>
 27. Wiltfang J, Rohnen M, Egberts JH, et al. Man as a living bioreactor: prefabrication of a custom vascularized bone graft in the gastrocolic omentum. *Tissue Eng C Methods*. 2016;22(8):740-746. <https://doi.org/10.1089/ten.TEC.2015.0501>
 28. Kokemueller H, Spalthoff S, Nolff M, et al. Prefabrication of vascularized bioartificial bone grafts in vivo for segmental mandibular reconstruction: experimental pilot study in sheep and first clinical application. *Int J Oral Maxillofac Surg*. 2010;39(4):379-387. <https://doi.org/10.1016/j.ijom.2010.01.010>

How to cite this article: Naujokat H, Spille J, Bergholz R, Wieker H, Weitkamp J-T, Wiltfang J. Robot-assisted scaffold implantation and two-stage flap raising of the greater omentum for reconstruction of the facial skeleton: description of a novel technique. *Int J Med Robot*. 2022;18(5):e2429. <https://doi.org/10.1002/rcs.2429>